

Massive malignant pleural effusion due to lung adenocarcinoma in 13-year-old boy

Reza Afghani¹, Amir Hajimohammadi¹, Ramin Azarhoush²,
Vahideh Kazemi-Nejad², Behrouz Yari¹ and
Mona Rezapour Esfahani³

Abstract

A 13-year-old boy with no risk factors for lung cancer presented with a massive left-sided pleural effusion and a mediastinal shift on chest radiography and computed tomography. A chest tube drained bloody pleural fluid with an exudative pattern. A pleural biopsy and wedge biopsy of the left lower lobe revealed mucinous adenocarcinoma in the left lower lobe wedge biopsy and metastatic adenocarcinoma in the pleural biopsy. The patient is currently undergoing chemotherapy. Radiotherapy is planned after shrinkage of the tumor. Adenocarcinoma of the lung is very rarely seen in teenagers or children, especially in the absence of risk factors.

Keywords

Malignant, Pleural effusion, Lung, Adenocarcinoma

Introduction

Adenocarcinoma of the lung arises from atypical adenomatous hyperplasia progressing to bronchioloalveolar carcinoma which then transforms into invasive adenocarcinoma. This tumor is the most common type of lung cancer in women and nonsmokers, but the average age of patients is 45 years, and it is very rarely seen in teenagers or children.^{1,2} The prognosis of primary adenocarcinoma in adults and children is equally poor.³ There is a strong relationship between risk factors (smoking, underlying infections, air pollution, genetic) and adenocarcinoma, but in rare cases, none of these risk factors are detected.

Case report

A 13-year-old boy, who was treated for cough, coryza, chills and fever for one month with a poor response to medical therapy, presented with a massive left-sided pleural effusion and a mediastinal shift on chest radiography and computed tomography (Figure 1). He had no history of trauma or family history of cancer, and he was not an active or passive smoker. He was tachypneic (28 breaths min⁻¹) but afebrile. On physical examination, respiratory sounds were absent on the left side.

A chest tube was inserted and he was transferred to the intensive care unit. Because of unilateral bloody pleural fluid with an exudative pattern (Table 1), thoracoscopy was performed via a camera inserted into the chest tube hole. We observed a hepatized lung with severe pleural inflammation, thus a lateral minithoracotomy was performed for pleural biopsy and wedge biopsy of the left lower lobe (Figure 2). Pathology revealed mucinous adenocarcinoma in the left lower lobe wedge biopsy and metastatic adenocarcinoma in the pleural biopsy (Figure 3). Because of the family's low economic status, we could not perform immunohistochemistry. Smear and culture of the pleural fluid were negative for tuberculosis. Cytology of the pleural fluid was

¹Department of Surgery, 5 Azar Hospital, Golestan University of Medical Sciences, Gorgan, Iran

²Department of Pathology, 5 Azar Hospital, Golestan University of Medical Sciences, Gorgan, Iran

³Clinical Research Development Unit (CRDU), 5 Azar Hospital, Golestan University of Medical Sciences, Gorgan, Iran

Corresponding author:

Reza Afghani, Department of Surgery, 5 Azar Hospital, Golestan University of Medical Sciences, Gorgan, Iran.

Email: af_med75@yahoo.com

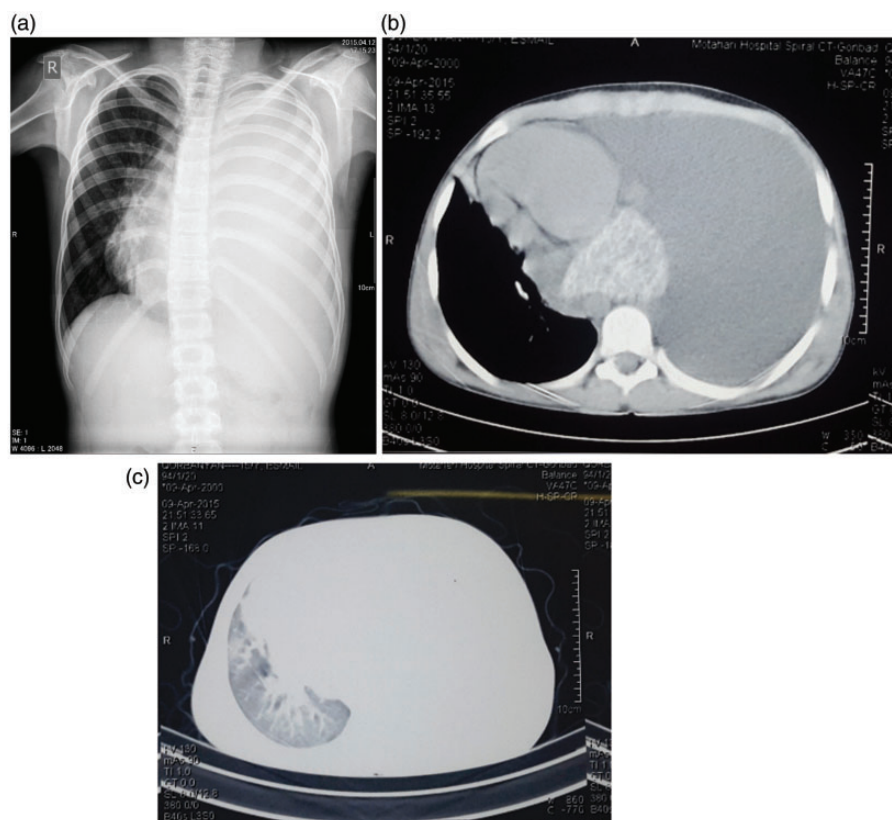

Figure 1. (a) Chest radiograph, (b) conventional computed tomography (mediastinal view), and (c) high-resolution computed tomography (parenchymal view) before chest tube insertion.

Table 1. Pleural fluid analysis.

Variable	Pleural fluid	Serum
Glucose (g-dL^{-1})	76	97
Protein (g-dL^{-1})	4.6	6.5
Albumin (g-dL^{-1})	3.5	5
Lactic dehydrogenase (U-L^{-1})	384	517

positive for malignancy. Some tumor markers were elevated (Table 2). Fiberoptic bronchoscopy after expansion of the lung showed no endobronchial lesion. Metastatic evaluations, including brain and abdominopelvic computed tomography and a bone scan, were negative. Chemotherapy with cisplatin and gemcitabine was started. The patient has completed the 4th course and 2 additional courses remain. Radiotherapy is our next plan after shrinkage of the tumor. So far, his condition is good and the response to treatment is acceptable.

Discussion

Primary pulmonary neoplasms are extremely rare in children, and metastatic tumors of nonpulmonary

origin (osteogenic sarcoma, Wilms tumor, and rhabdomyosarcoma) are more prevalent than primary lung cancers.⁴ Benign tumors constitute the majority of primary pulmonary neoplasms. The clinical presentation of lung cancer includes local symptoms that can be bronchopulmonary, non-bronchopulmonary, or from metastatic disease, and may also be due to paraneoplastic syndrome.⁵ Symptoms can mimic a common cold or pneumonia, and chest radiographs may be similar to pneumonia consolidation of the lung.⁶ In every patient who receives medication for pneumonia, the diagnosis should be established by chest radiography. Recurrent pneumonia and failure to improve with medical treatment should raise suspicion of underlying problems such as malignancy.¹ The prognosis for primary malignancy in children is best for endocrine or mucoepidermoid tumors, but as in adults, the outcome for adenocarcinoma is poor, especially in patients with metastatic disease where surgery is excluded from multimodality therapy. Primary lung adenocarcinoma in children frequently presents as metastatic disease at diagnosis, and the median survival is 6–9 months.^{7,8}

Immunohistochemistry can help to confirm the lung as the primary source of metastatic adenocarcinoma. In our patient, because of the family's economic status, we could not perform positron-emission tomography for

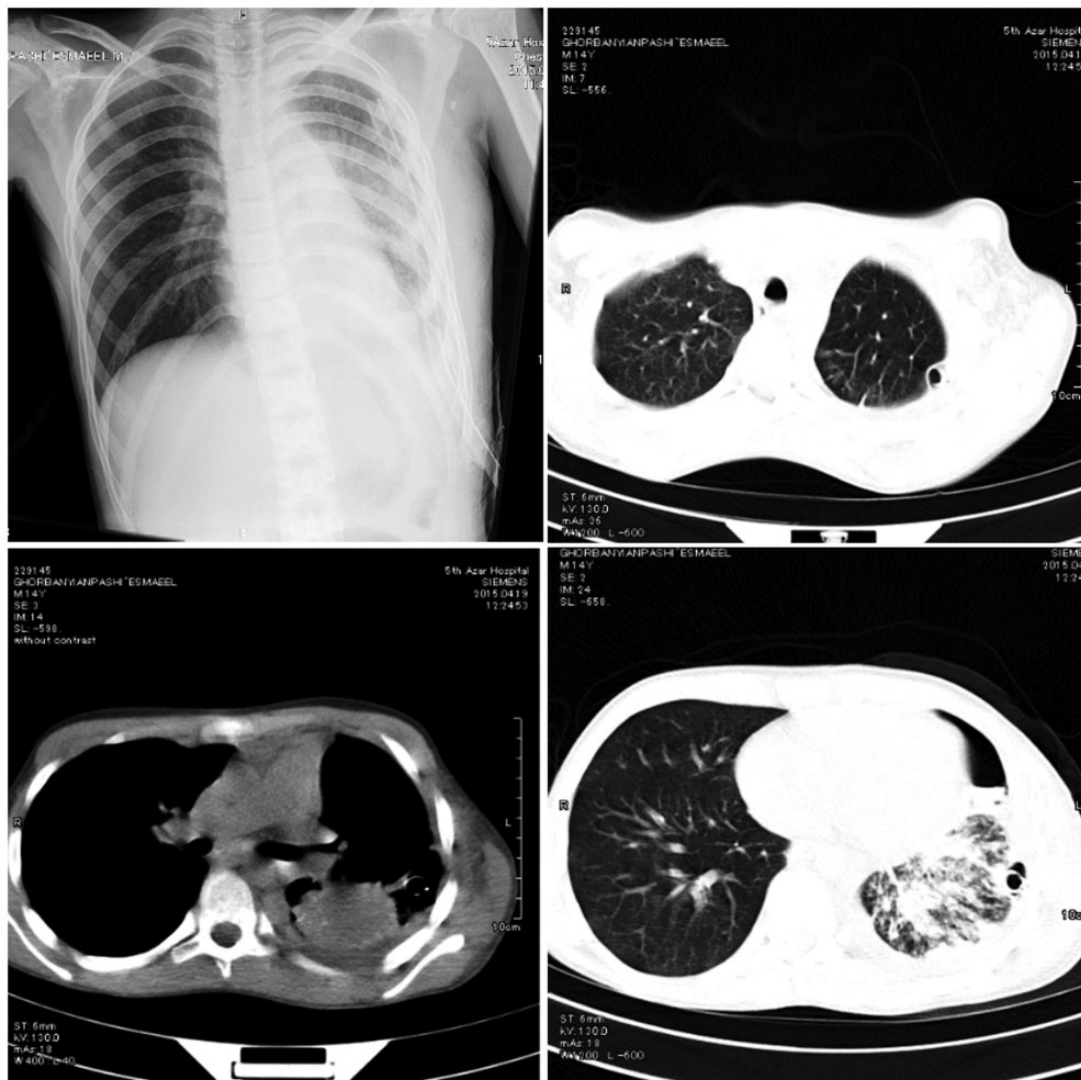

Figure 2. (a) Chest radiograph, (b) parenchymal view of the left upper lobe, (c) mediastinal view of the left lower lobe, and (d) parenchymal view of the left lower lobe after thoracotomy.

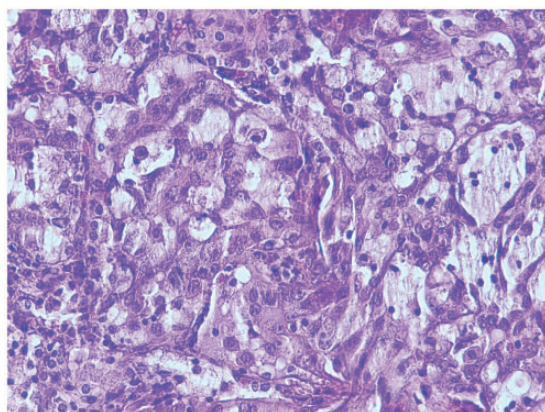

Figure 3. Pathology revealing a mucinous adenocarcinoma: hyperchromic nuclei with mitosis and atypia. Hematoxylin and eosin stain, original magnification $\times 40$.

Table 2. Serum tumor markers.

Tumor marker	Value	Normal range
Carcinoembryonic antigen	13.1	3.5–5
Carbohydrate antigen 19-9	318.4	0–35
Beta-human chorionic gonadotropin	1.5	0–15
Alpha fetoprotein	1	0.2–8.8
Beta-2 microglobulin	1.1	≤ 3

staging, immunohistochemistry for definite diagnosis, or molecular testing to establish the histologic subtype and decide systemic therapy. We started 6 courses of gemcitabine ($1000 \text{ mg m}^{-2} \cdot \text{day}^{-1}$ on days 1 and 8) plus cisplatin ($75 \text{ mg m}^{-2} \cdot \text{day}^{-1}$ on day 1) with a week between courses. At the end of 4th course, the tumor

response to chemotherapy was acceptable. More follow-up after completion of treatment is needed to document final survival.

Acknowledgements

We acknowledge the contribution of Dr. Seyed Reza Khandoozi (oncologist of 5 Azar hospital in Gorgan, Iran) in our case report and treatment of our patient.

Declaration of conflicting interests

The author(s) declared no potential conflicts of interest with respect to the research, authorship, and/or publication of this article.

Funding

The author(s) received no financial support for the research, authorship, and/or publication of this article.

References

1. Liu NS, Spitz MR, Kemp BL, et al. Adenocarcinoma of lung in young patient: the M. D. Anderson experience. *Cancer* 2000; 88: 1837–1841.
2. Ramalingam S, Pawlish K, Gadgeel S, Demers R and Kalemkerian GP. Lung cancer in young patients: analysis of a Surveillance, Epidemiology, and End Results database. *J Clin Oncol* 1998; 16: 651–657.
3. Eggli KD and Newman B. Nodules, masses, and pseudo-masses in pediatric lung [Review]. *Radiol Clin North Am* 1993; 31: 651–666.
4. Cohen MC and Kaschula RO. Primary pulmonary tumors in childhood: a review of 31 years' experience and the literature [Review]. *Pediatr Pulmonol* 1992; 140: 222–232.
5. Dishop MK and Kuruvilla S. Primary and metastatic lung tumors in the pediatric population: a review and 25-year experience at a large children's hospital. *Arch Pathol Lab Med* 2008; 132: 1079–1103.
6. Park JA, Park HJ, Lee JS, et al. Adenocarcinoma of lung in never smoked children. *Lung Cancer* 2008; 61: 266–269.
7. Wislez M, Beer DG, Wistuba I, et al. Molecular biology, genomics, and proteomics in bronchioloalveolar carcinoma. *J Thorac Oncol* 2006; 1(9 Suppl): S8–S12.
8. Lantuejoul S, Nicholson AG, Sartori G, et al. Mucinous cells in type I pulmonary congenital cystic adenomatoid malformation as mucinous bronchioloalveolar carcinoma precursors. *Am J Surg Pathol* 2007; 31: 961–969.